

Taller de Otoscopia

Dr. J. Maeso
Servei d'ORL
Hospital Municipal de Badalona

www.FormacionSanitaria.com

Otoscopia Normal

Rama larga del yunque



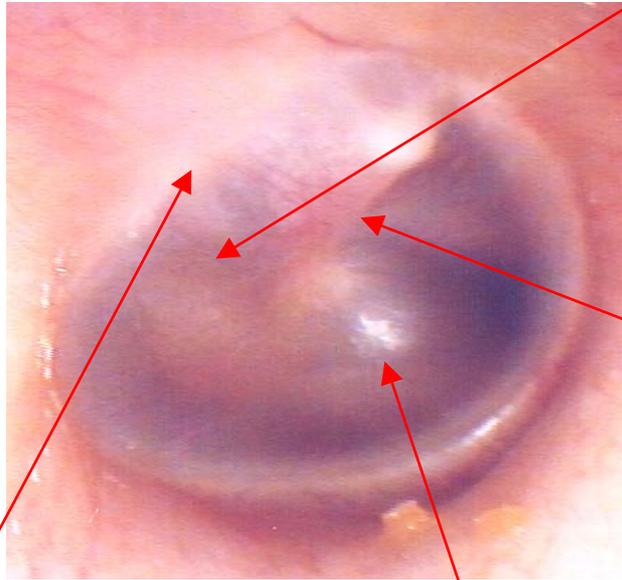

Mango del martillo

Triángulo luminoso

Nervio: Cuerda del Tímpano



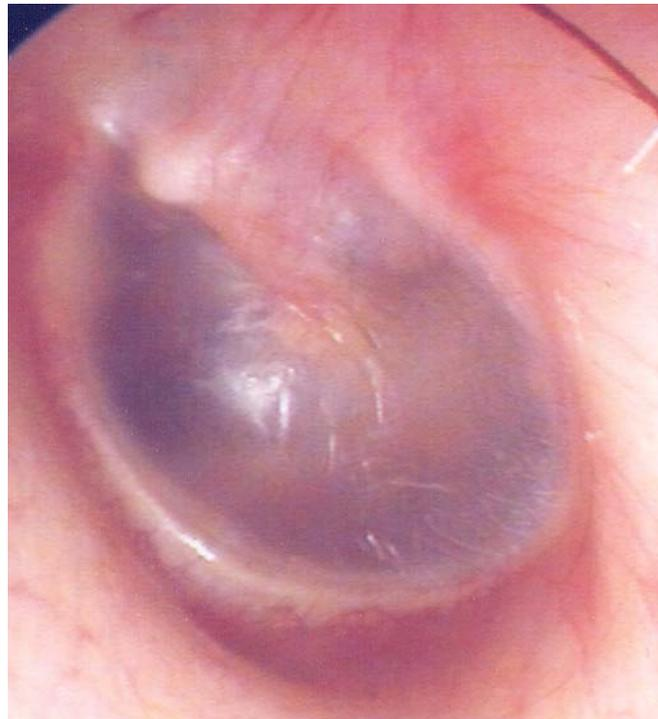

Triángulo luminoso

Mango del martillo



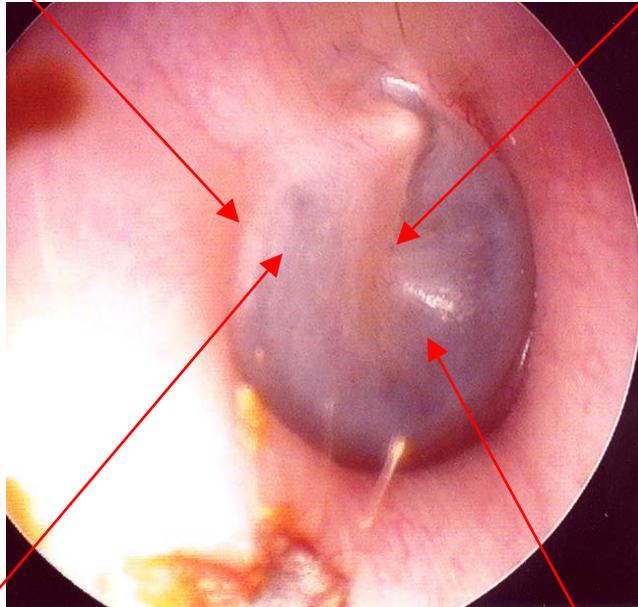

Rama larga del Yunque

Nervio: Cuerda del Tímpano





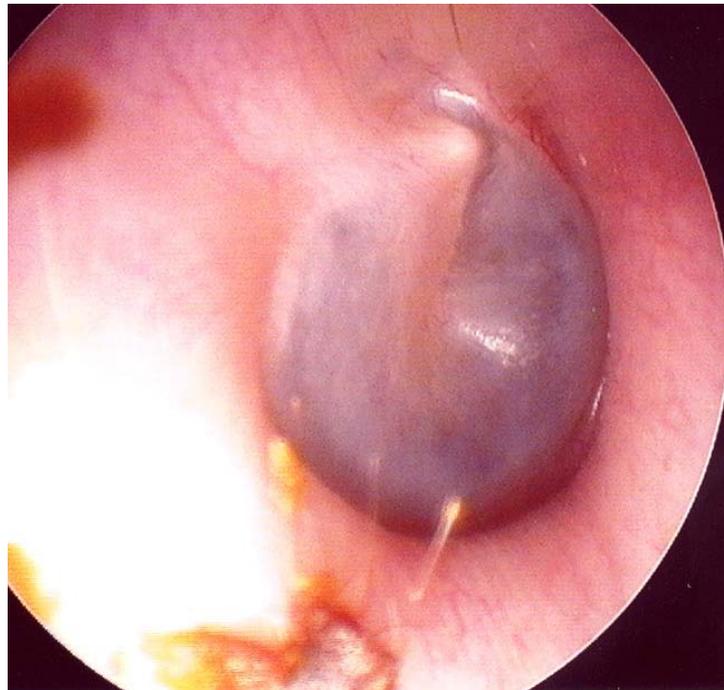

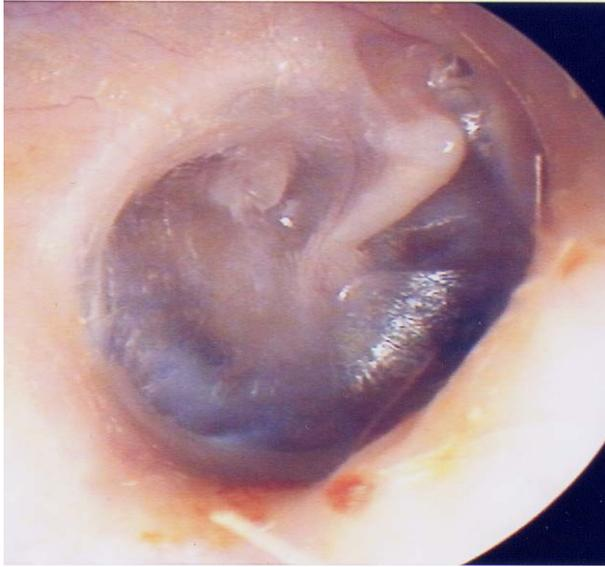

**Membranas timpánicas con atrofia moderada.
Ambos oídos de un mismo paciente, de 14 años,
sin ningún antecedente**



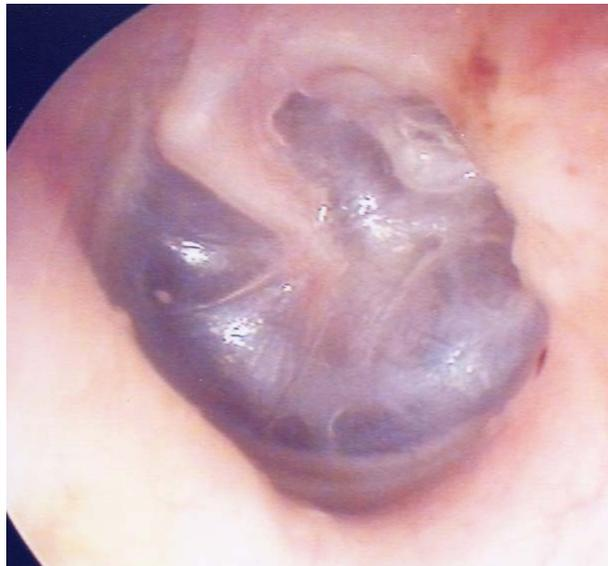

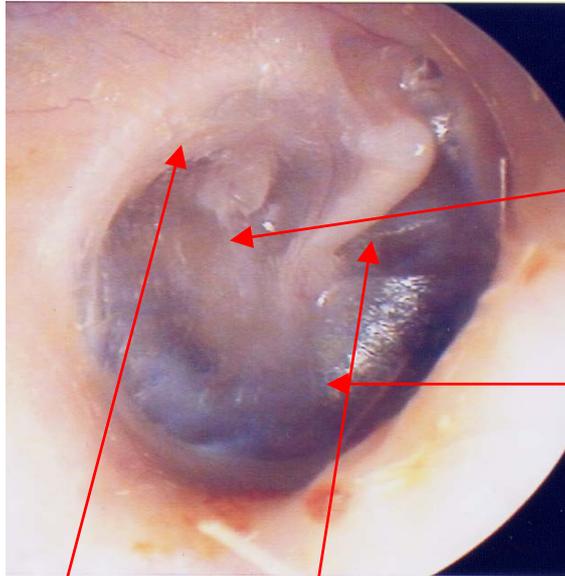

Rama larga del Yunque

Nervio: Cuerda del Tímpano

Triángulo luminoso

Mango del martillo

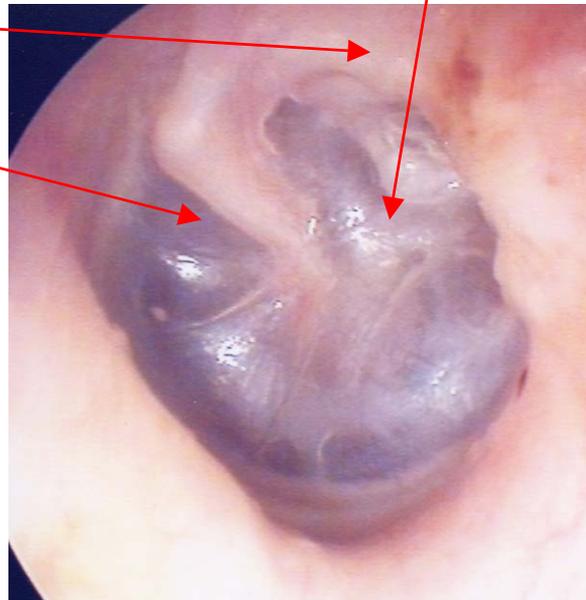

Osteomas de conducto

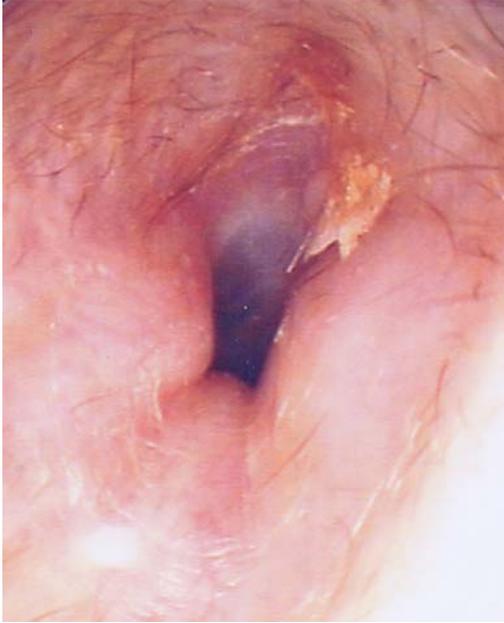

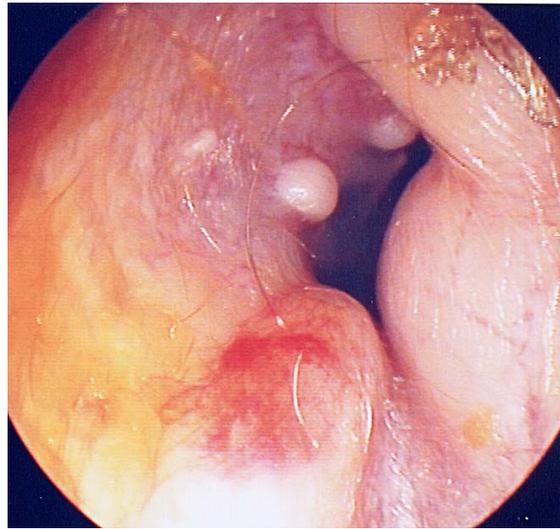

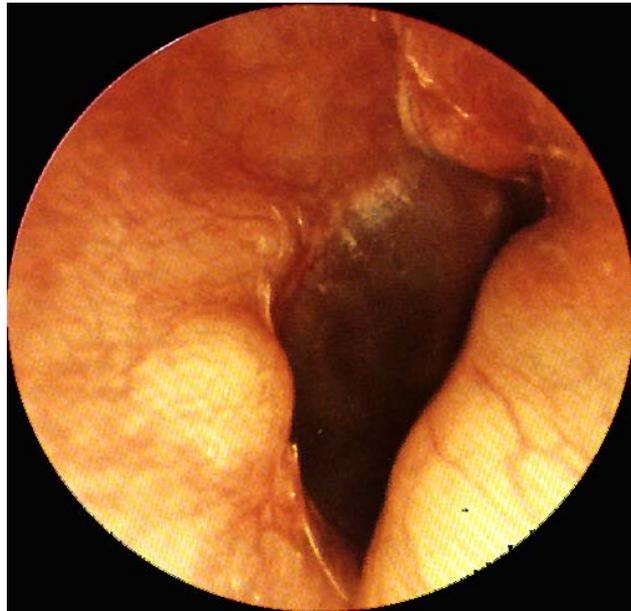

Otitis Externa

Miringitis Bullosas



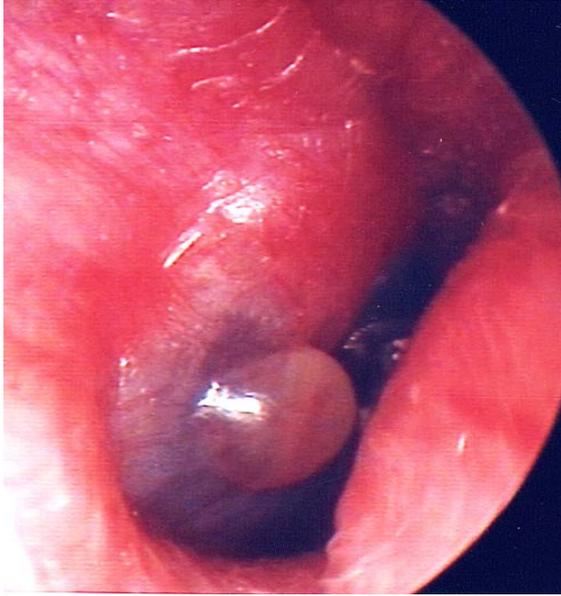

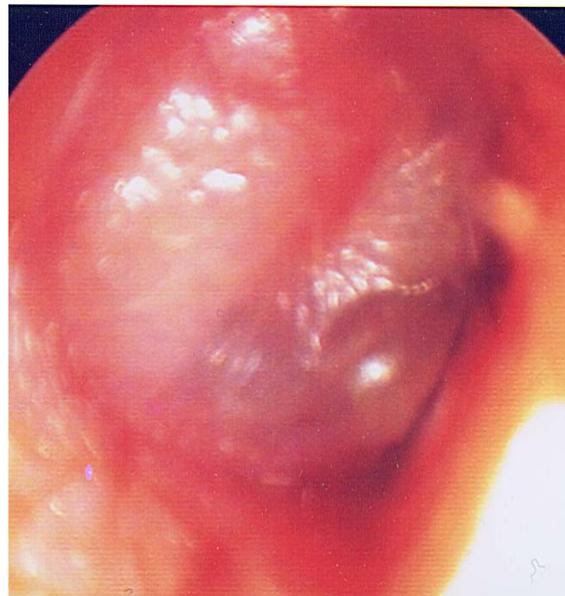

Otitis Externa difusa

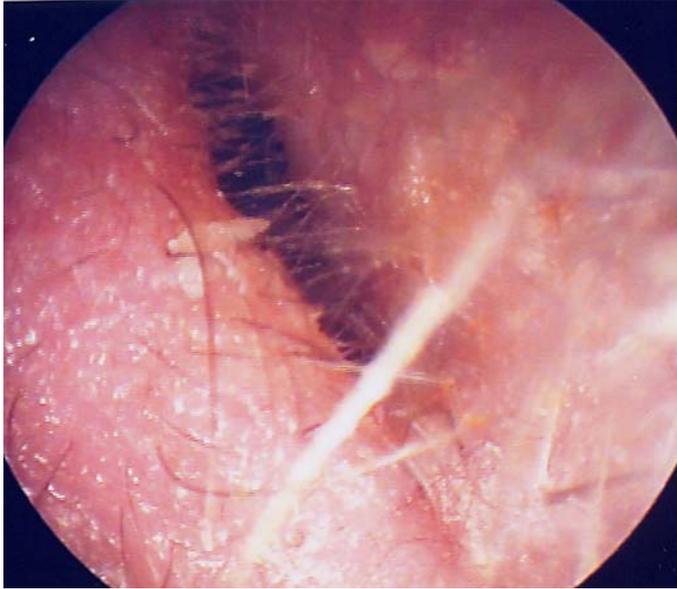

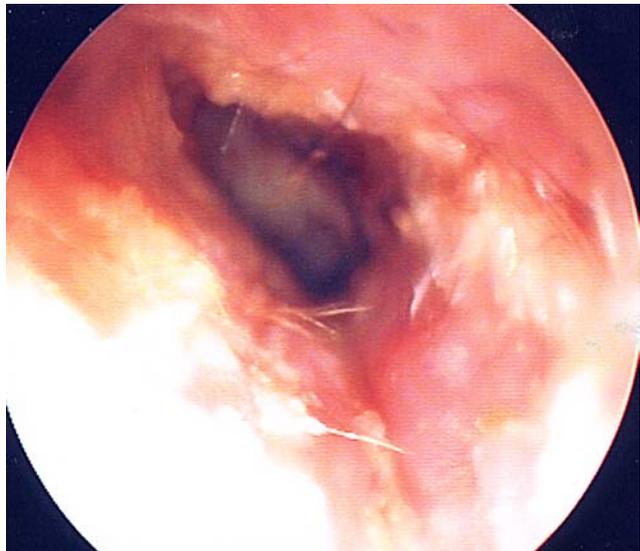

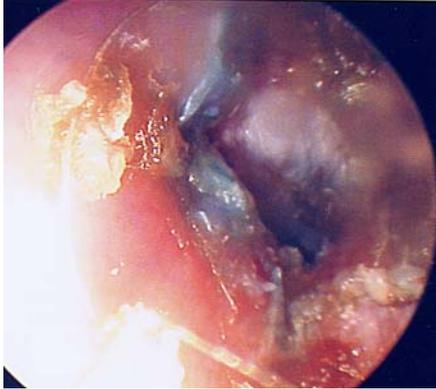

**Otitis externa difusa
por Pseudomona**



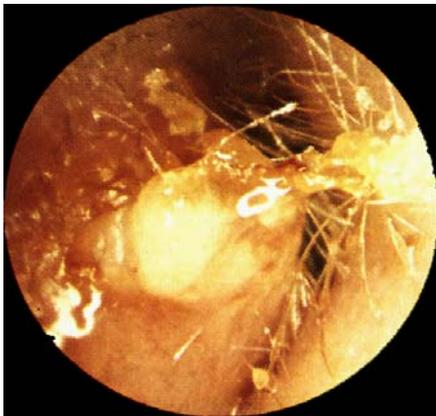

Forúnculo de CAE



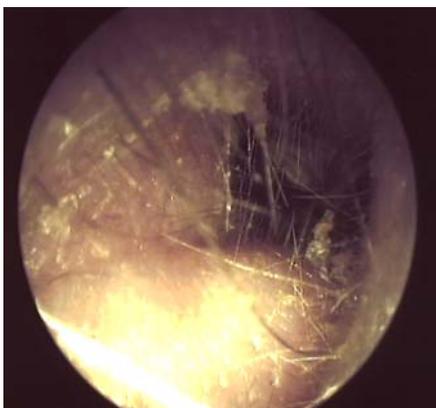

**Forúnculo de CAE:
drenaje espontáneo**



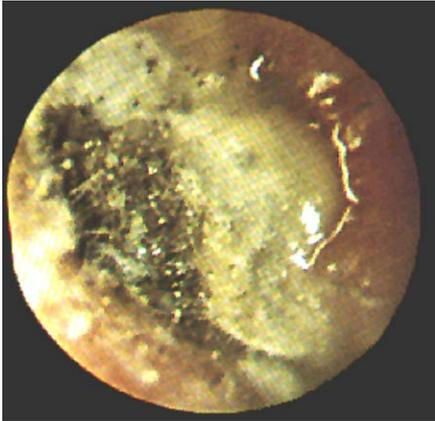

Otomycosis, con tapón micótico en CAE



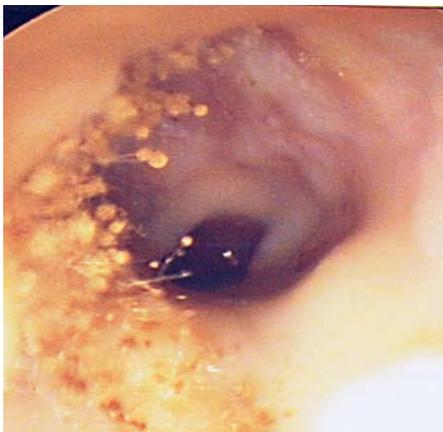

Oído izquierdo

Otomycosis en oídos con perforaciones timpánicas. Ambos oídos del mismo paciente.



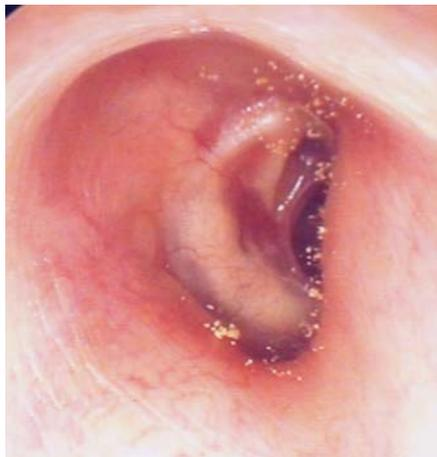

Oído derecho

Ramsay Hunt lesiones residuales

